Wound Architecture Determines the Intervention

Tattoo Architecture

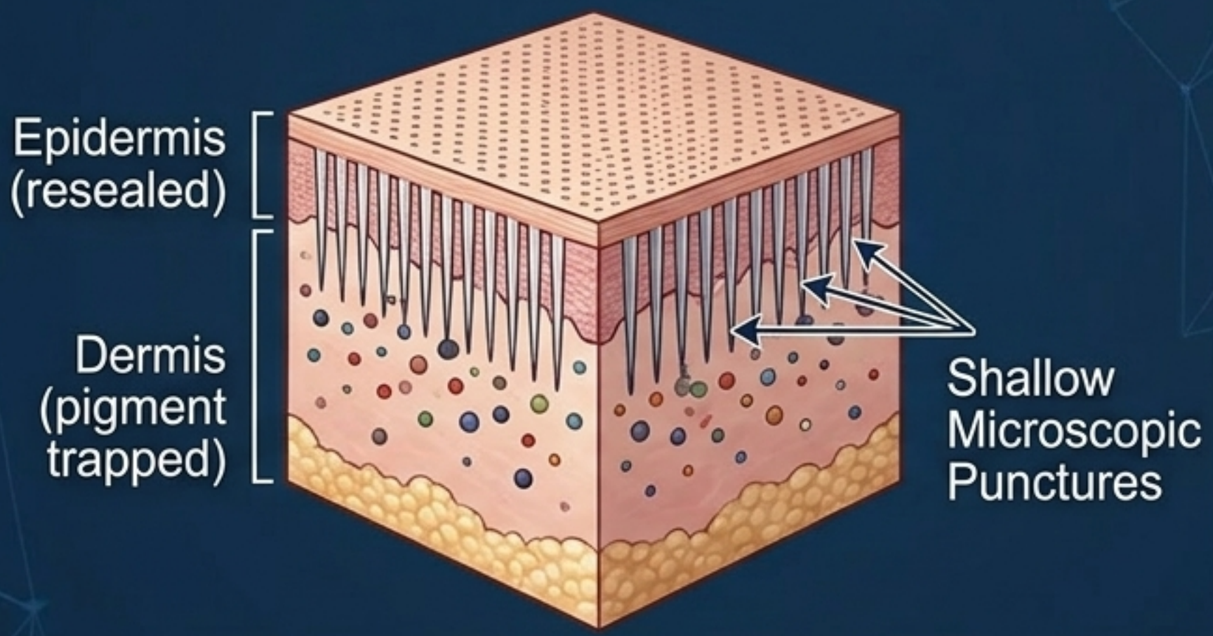

Piercing Architecture

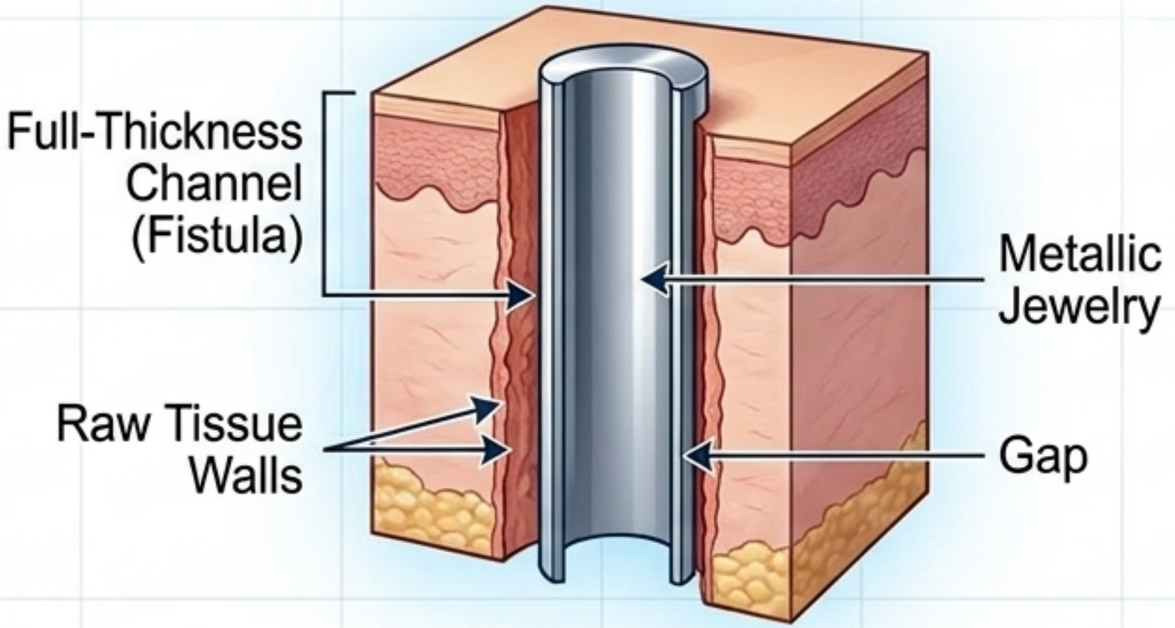

Thousands of shallow punctures	**Geometry**	Single full-thickness channel
Surface re-epithelialisation	**Healing Mechanism**	Fistula tract formation
Moist & Occlusive	**Ideal Environment**	Dry & Breathable