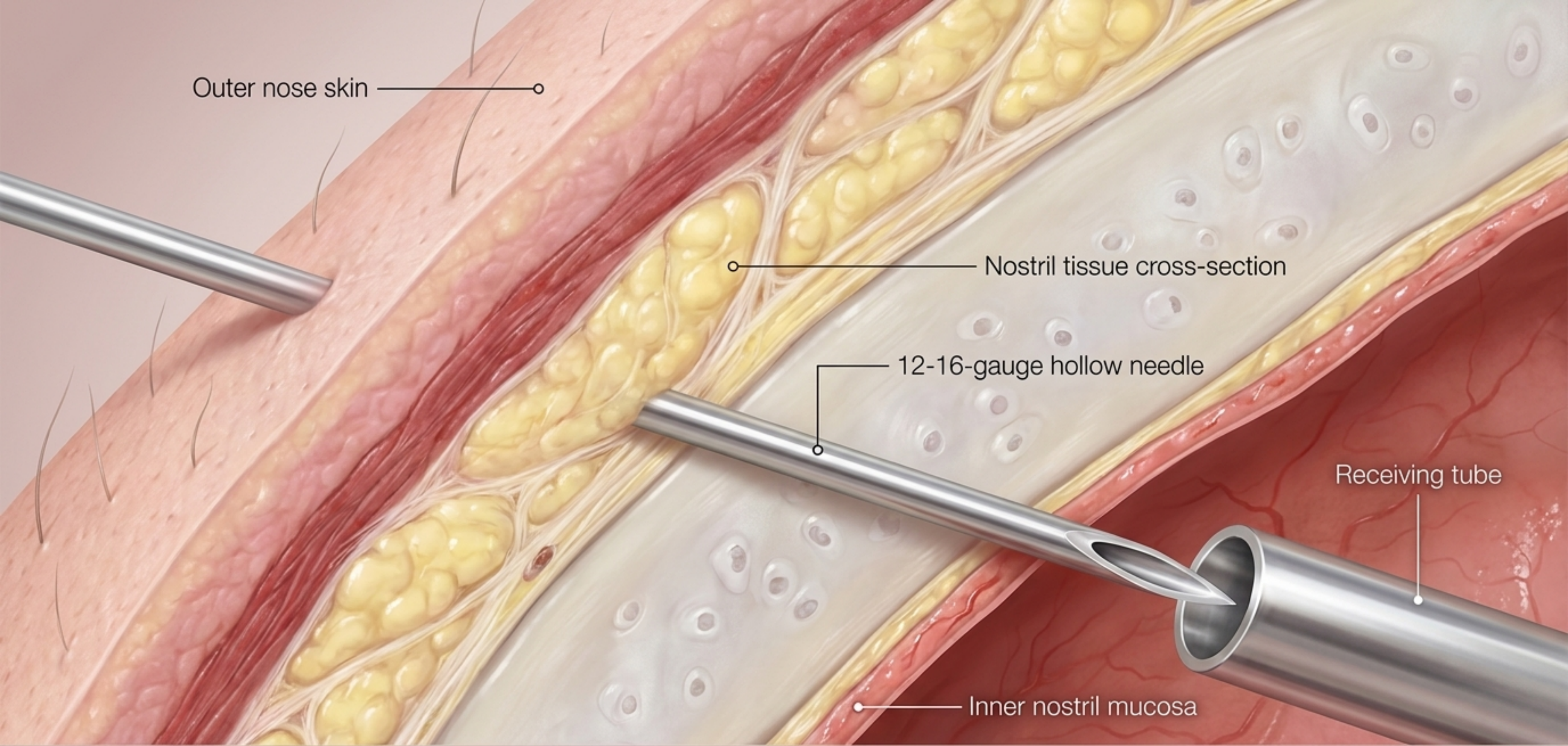




A receiving tube placed in the nostril catches the hollow-bore needle.

Nasal cartilage and mucosa penetration