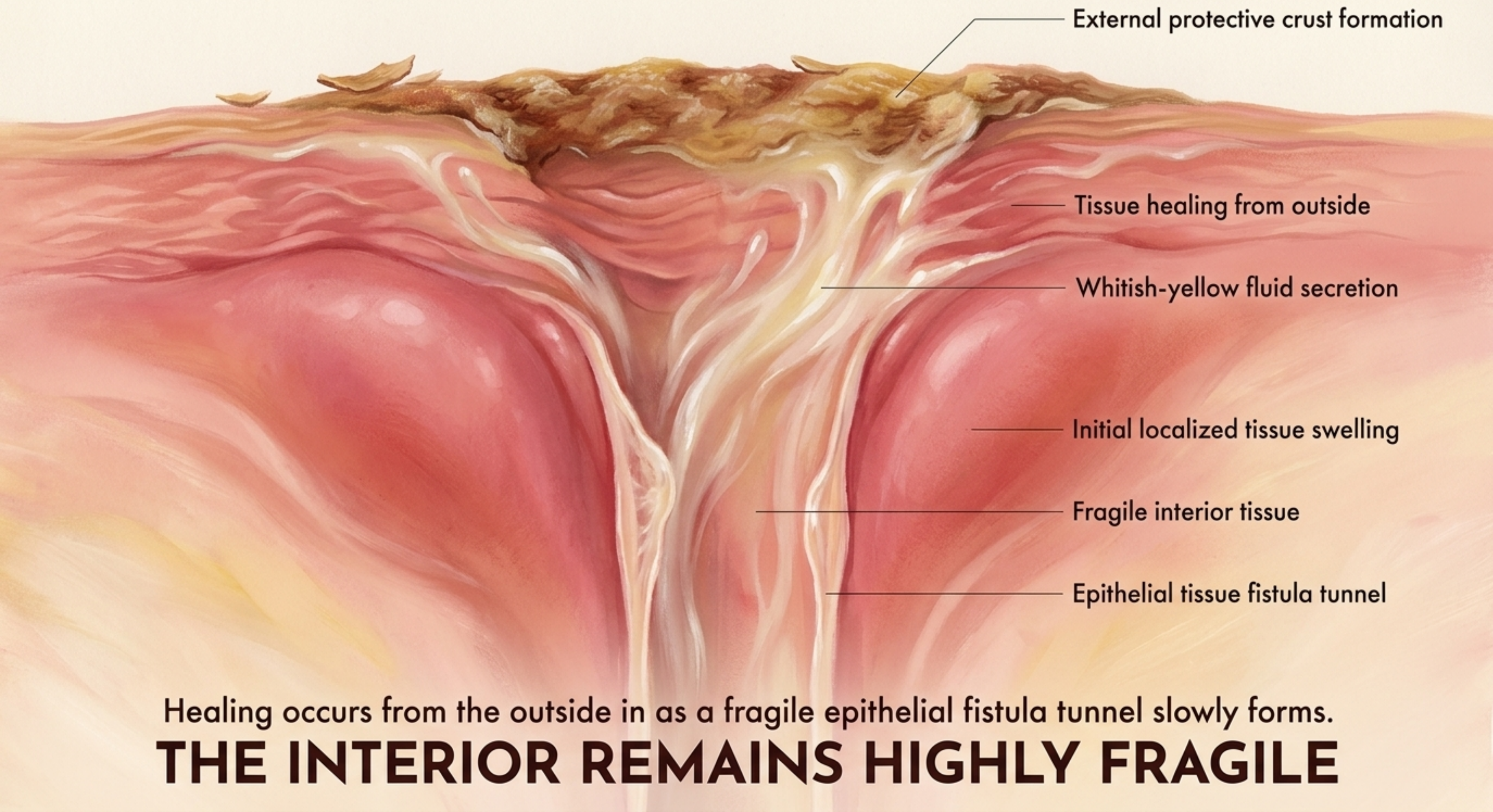




External protective crust formation

Tissue healing from outside

Whitish-yellow fluid secretion

Initial localized tissue swelling

Fragile interior tissue

Epithelial tissue fistula tunnel

Healing occurs from the outside in as a fragile epithelial fistula tunnel slowly forms.

THE INTERIOR REMAINS HIGHLY FRAGILE