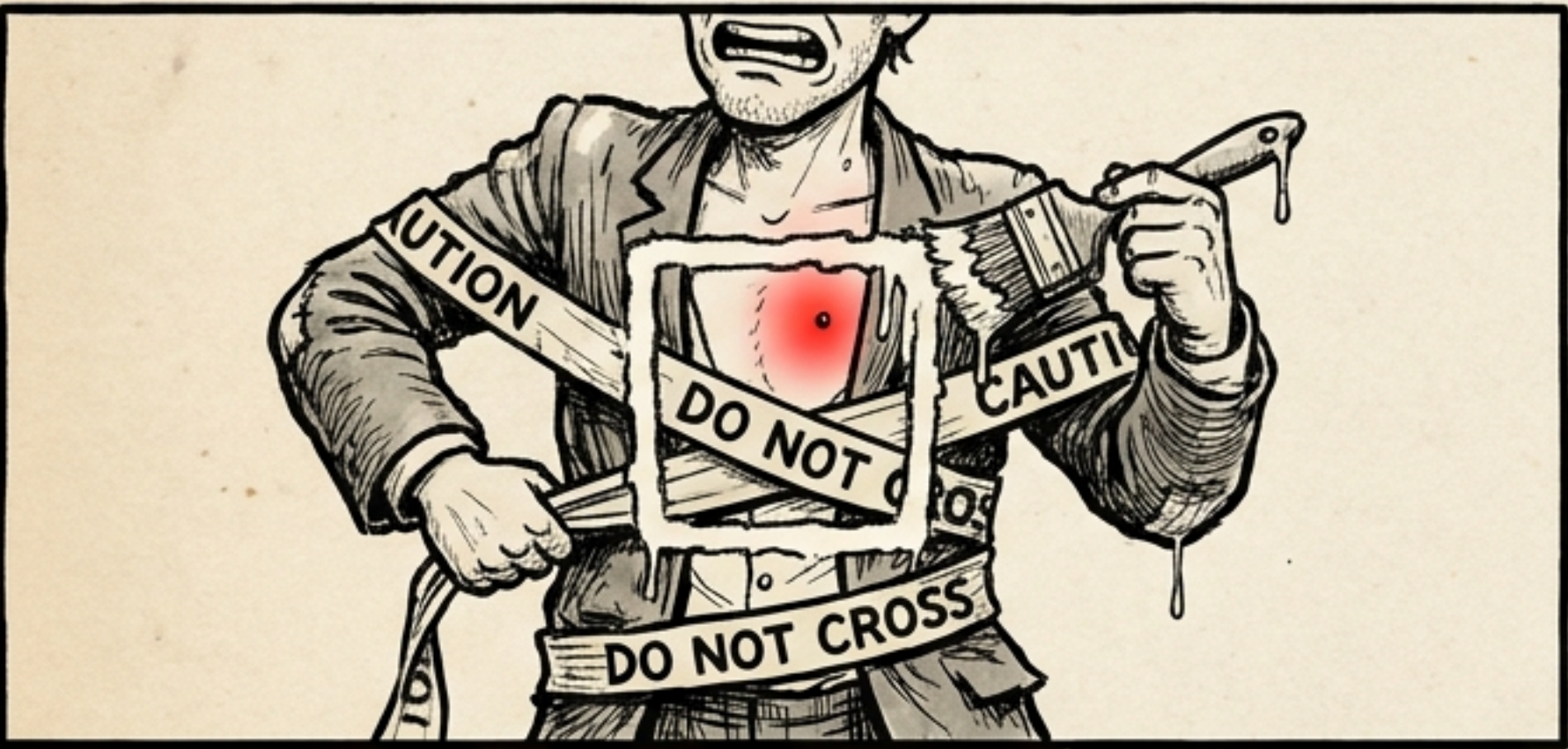




Rejection redness remains strictly confined to the tissue directly covering the jewelry.
Strict zoning laws were successfully applied to the clavicle.