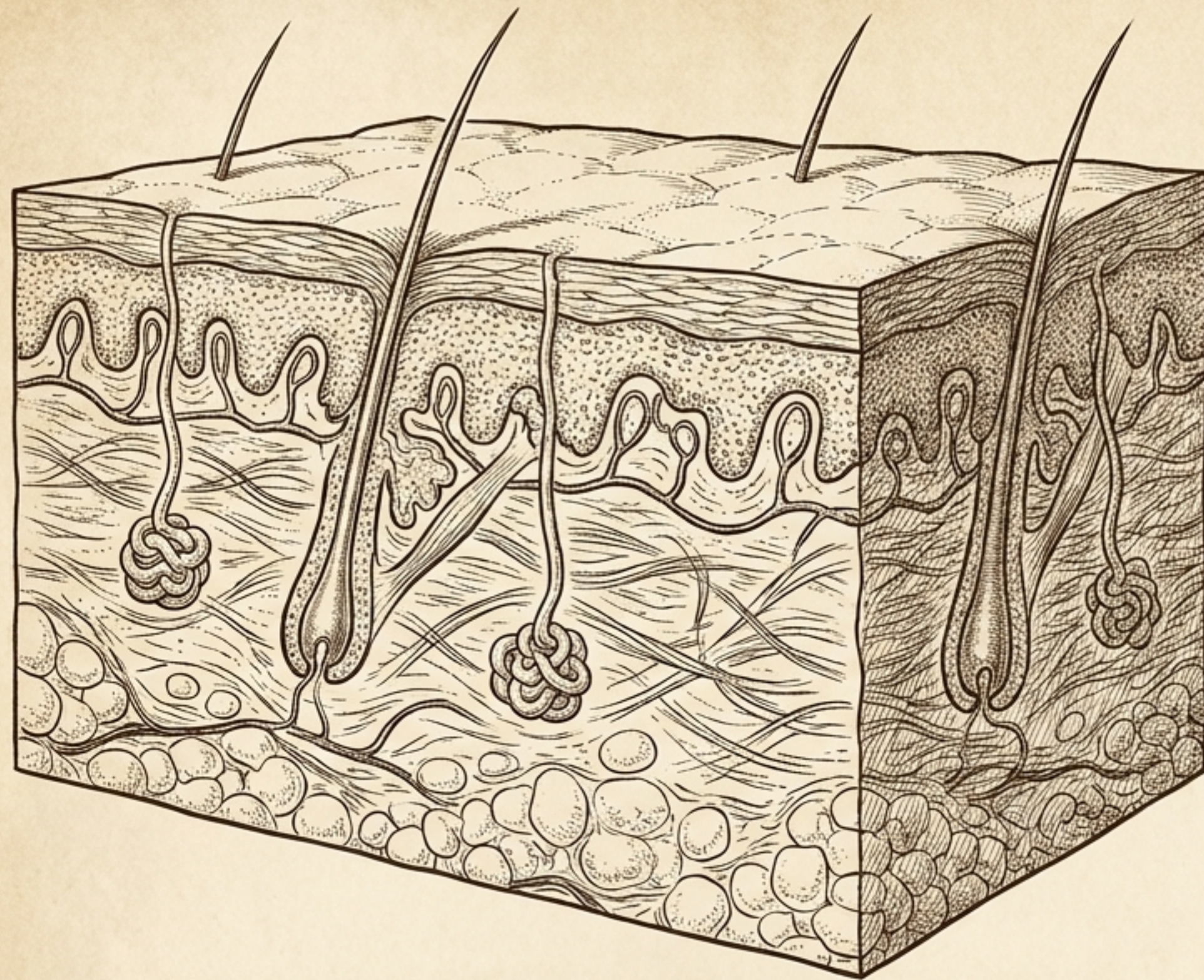




Avascular stratified squamous outer epithelium.

Superficial capillary-dense papillary matrix.

Depths range from 0.5 to 4.0.

Loose adipose-dominant hypodermal structure.

Dermal thickness dictates exact tool penetration requirements across human anatomy.
KNOW YOUR ANATOMICAL STRATA.