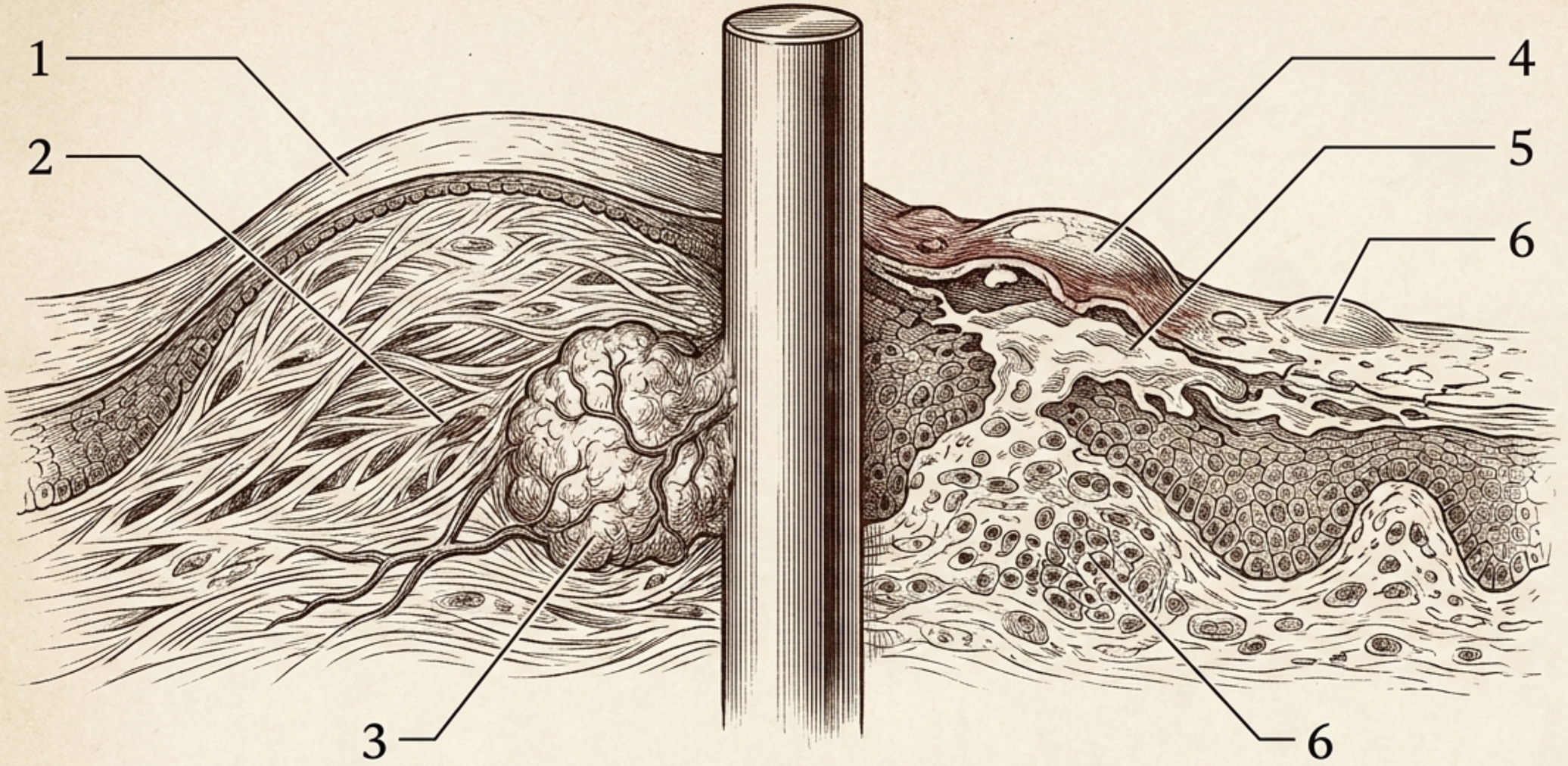


1. Hypertrophic scar: excess collagen
2. Granuloma: vascular tissue response
3. Irritation bump: mechanical trauma
4. Tea tree contact dermatitis
5. Disrupted epithelial moisture barrier
6. Cytotoxic chemical burn damage

*Most bumps are mechanical irritation or excess collagen, which harsh home remedies actively worsen through chemical damage.*

# NEVER APPLY TEA TREE OIL