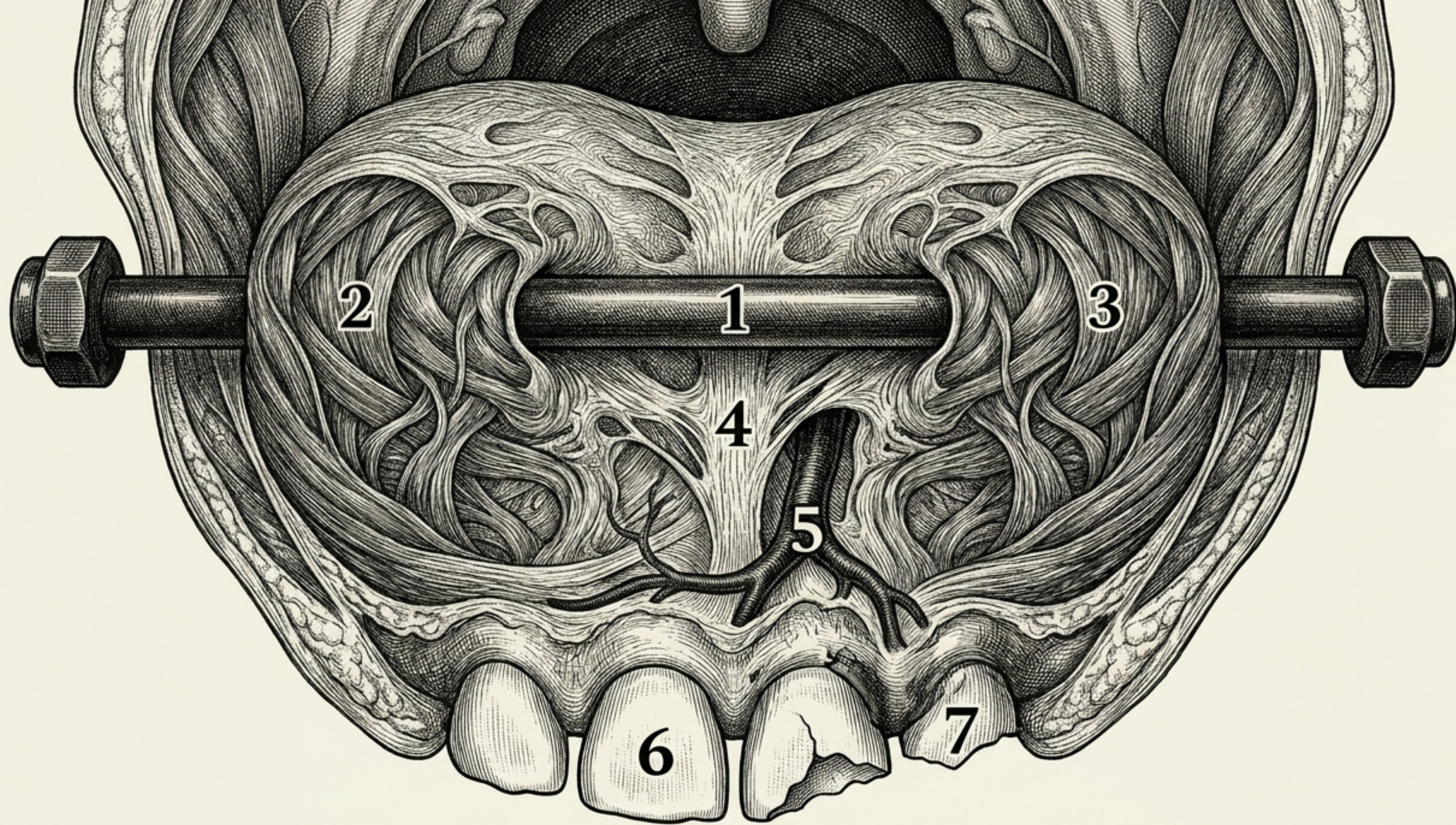




1. Horizontal metal barbell
2. Left longitudinal muscle group
3. Right longitudinal muscle group
4. Central fibrous lingual septum
5. Vena lingualis enamel
6. Front enamel
7. Receding gingival tissue

A horizontal snake eye piercing unnaturally pins two independent muscle groups together across the lingual septum.
CONSTANT FRICTION CAUSES GUM RECESSION AND ENAMEL EROSION.