

*Controlled medical-
grade abrasions*

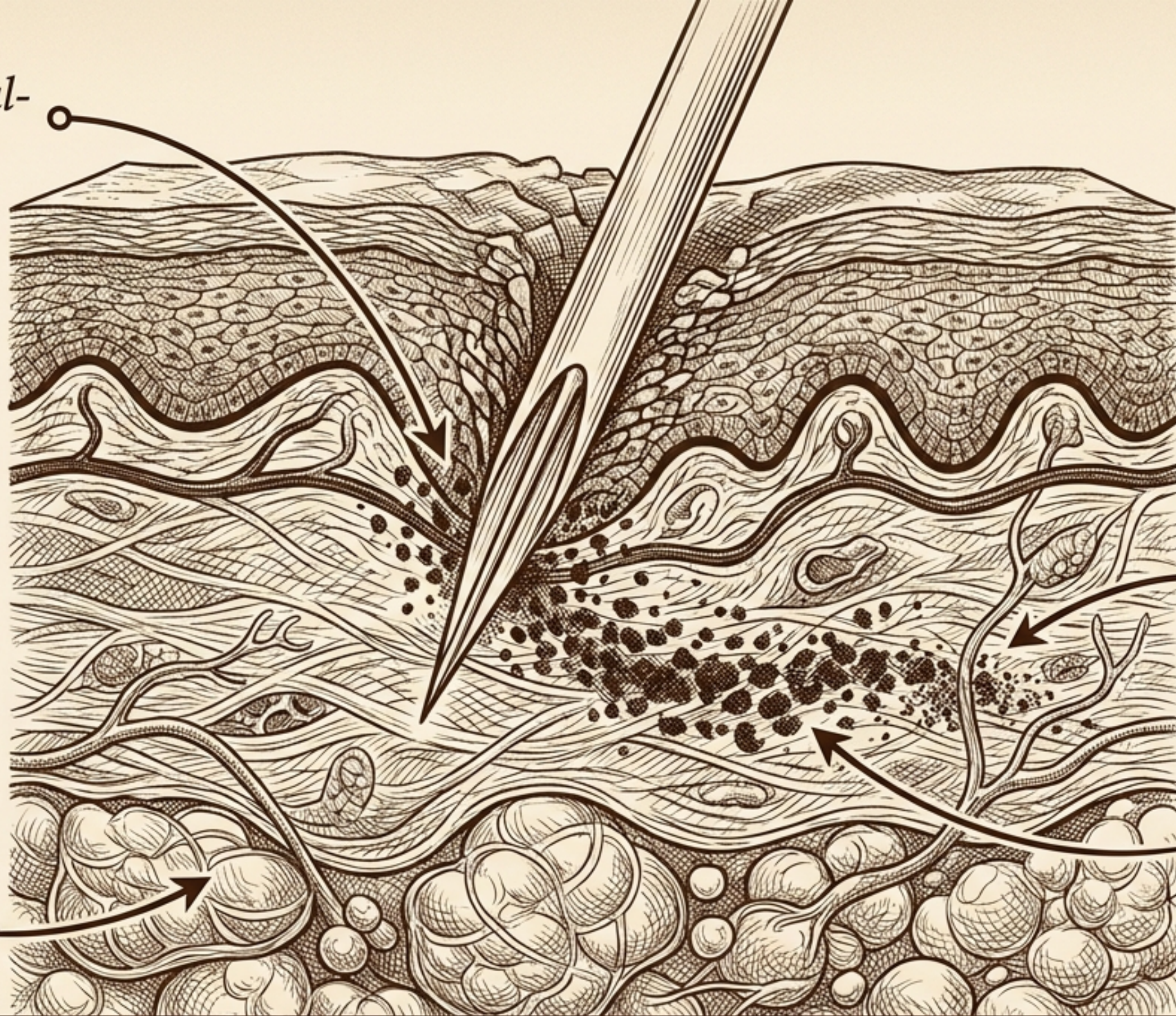
Epidermis

*Dermal-epidermal
junction*

Target dermis layer

*Deposited pigment
particles*

Subcutaneous fat



Your immune system identifies the tattoo as a controlled medical-grade abrasion requiring immediate cellular intervention.

THE ANATOMY OF SKIN TRAUMA