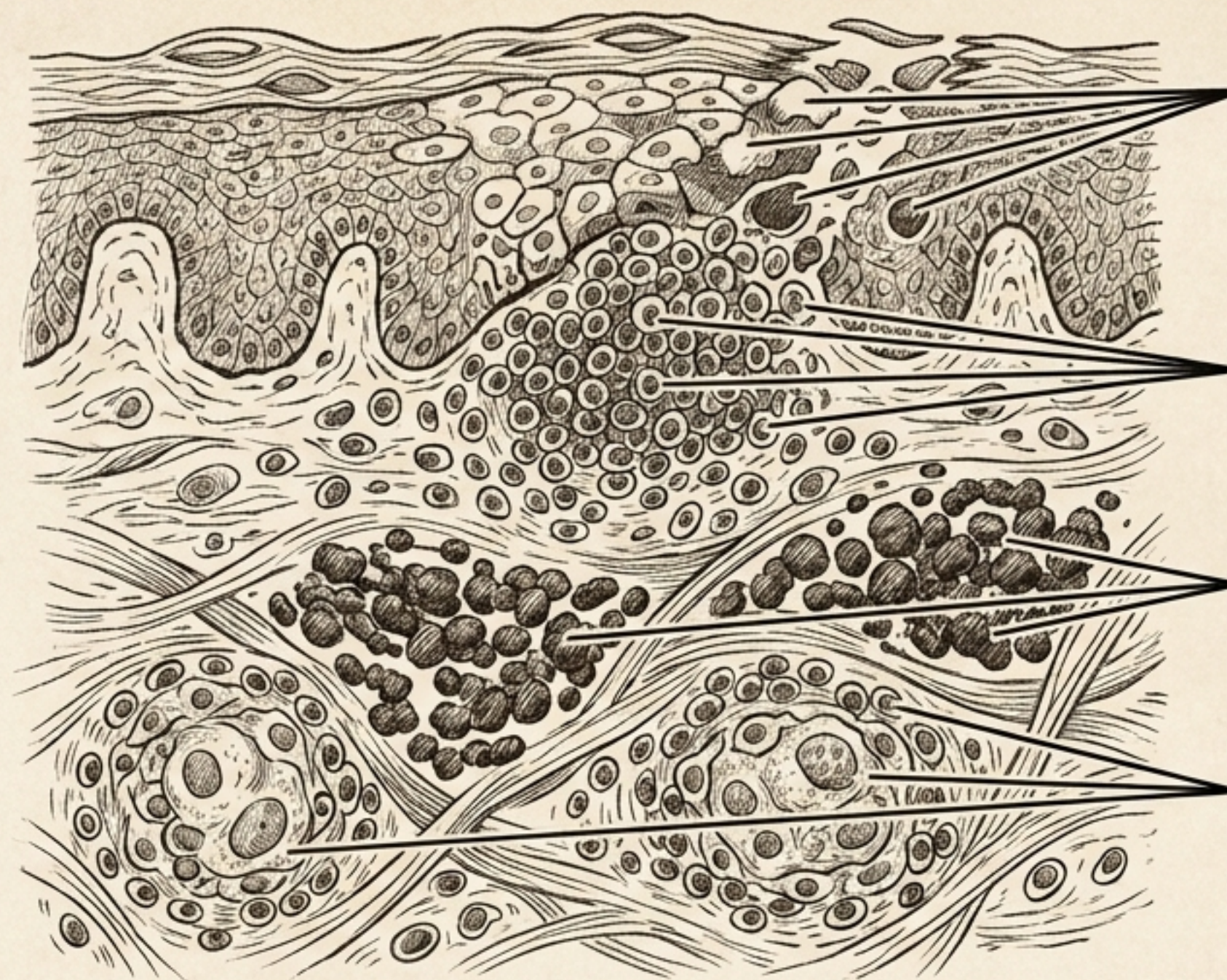




Epidermis shows
apoptotic keratinocytes.

Lymphocytes attack
the interface layer.

Pigments gather
in reticular dermis.

Granulomas form
around dense pigment.

Chronic allergic reactions involve interface dermatitis and deep histiocytic infiltrates.

Allergies alter skin architecture.