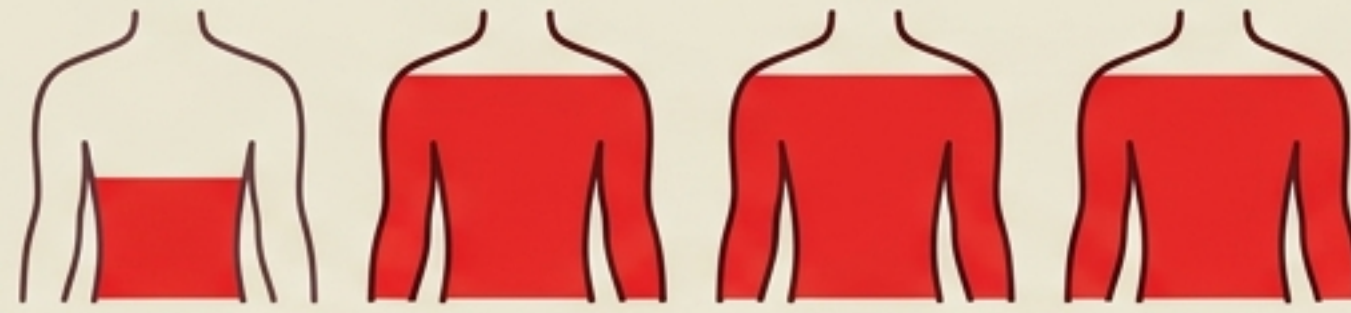


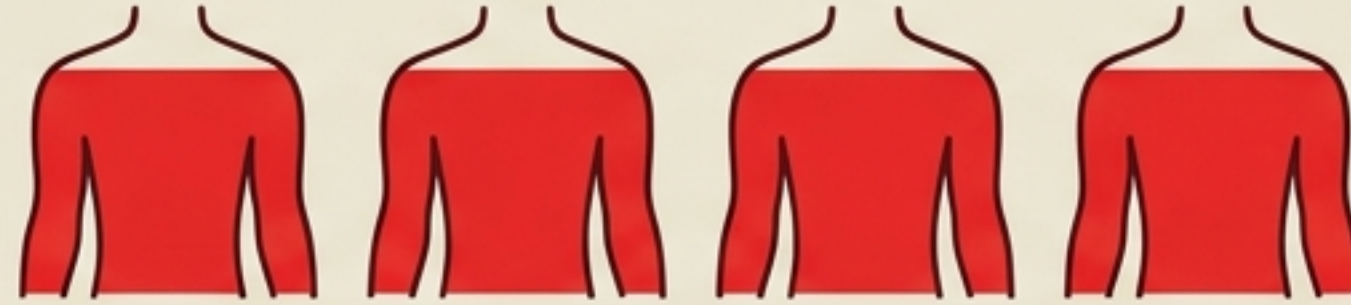
Intravital examination
of healed skin

9



Epidermal pigment
presence observed

16



Twelve retain
epidermal pigment

12



Four clear of
epidermal pigment

4

Epidermal cells can retain pigment long after surface healing.

TWELVE IN SIXTEEN RETAIN INK