

Superficial epidermal
tissue plane

Shallow jewellery
channel path

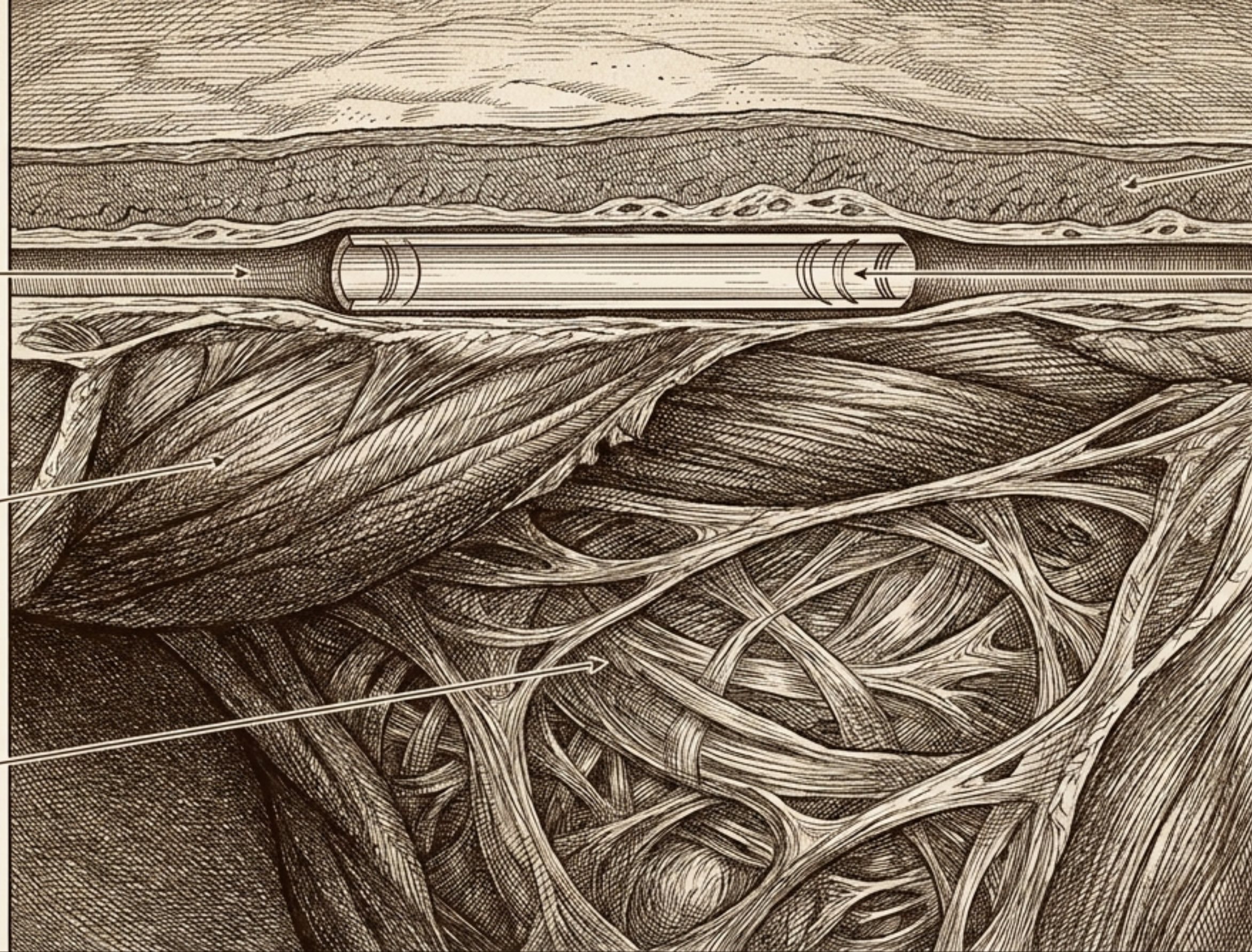
Mobile anterior
neck musculature

Underlying connective
tissue layer

Superficial epidermal
tissue plane

Shallow jewellery
channel path

High-movement
biological
environment



A surface piercing runs through a shallow plane beneath relatively mobile skin.

THE ANATOMICAL REALITY