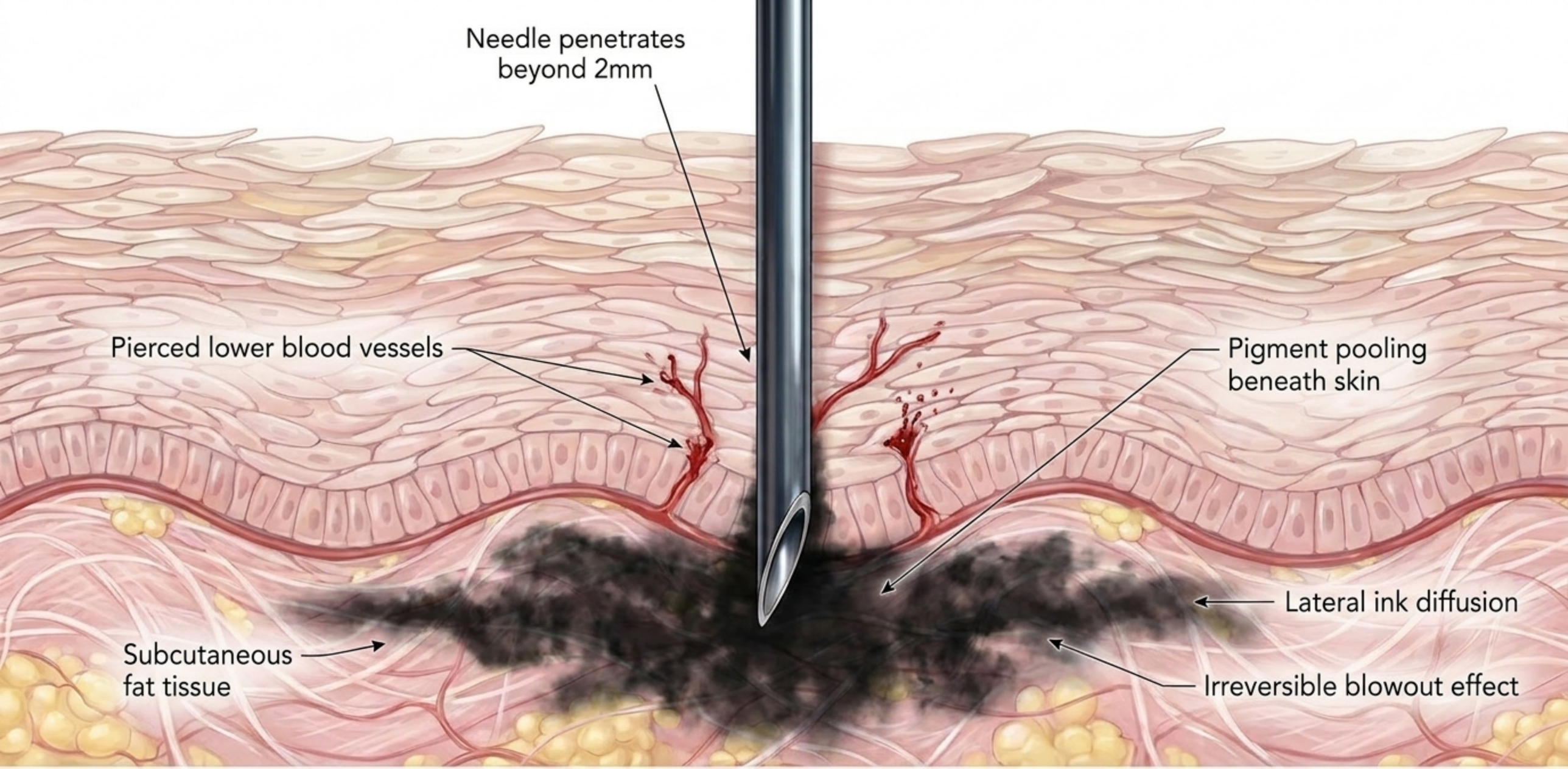

Needles driven past the dermis deposit pigment into loose fatty tissue where it spreads uncontrollably along the path of least resistance.

DEEP INSERTION CAUSES PERMANENT BLOWOUTS