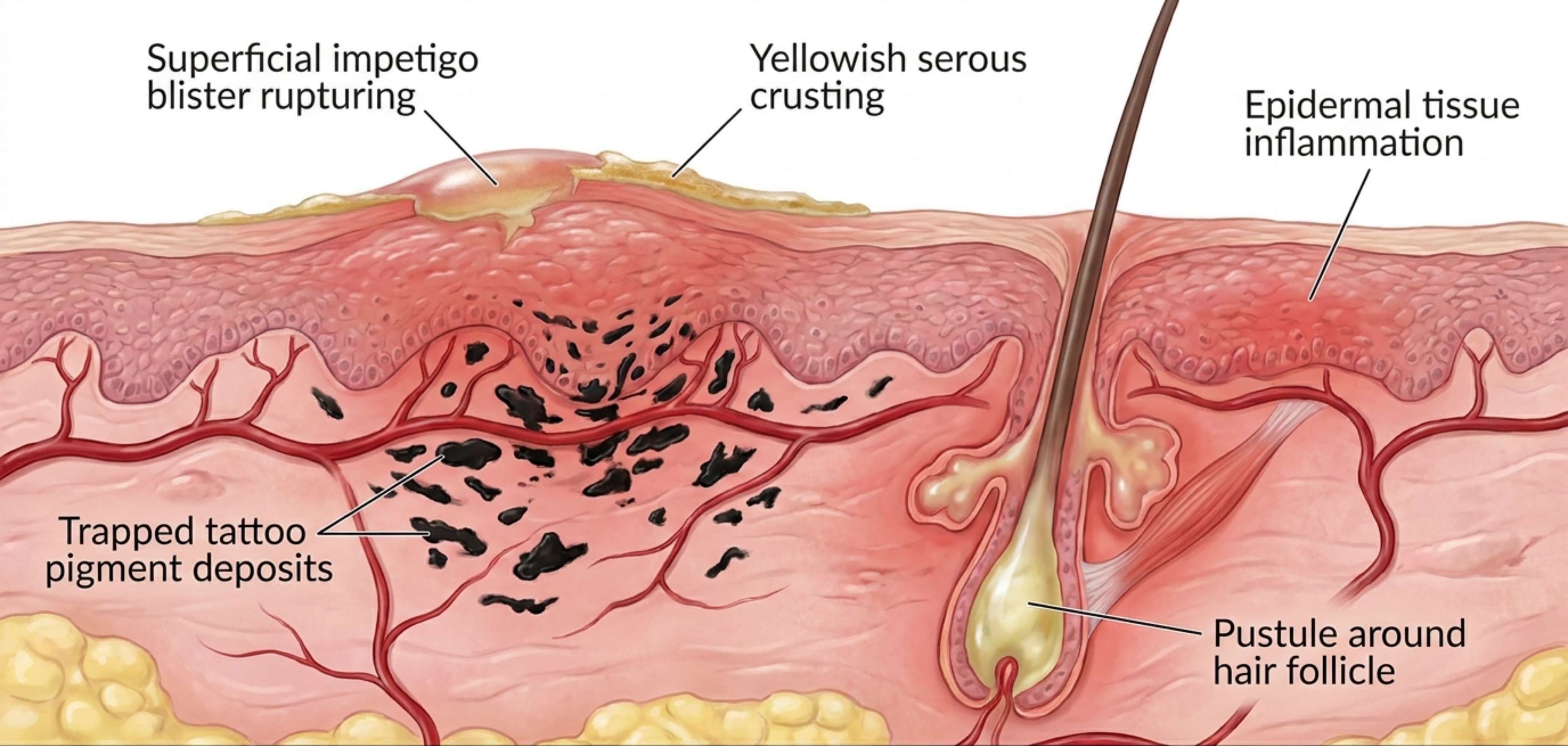




Superficial infections form pustules at hair follicles and serous crusts on the epidermis.

DAYS 1 TO 3: SUPERFICIAL INFECTION